Case Report

Autoimmune cholangitis presenting as pancreatic malignancy in a man with hand morphea

K.H. Katsanos, D.K. Christodoulou, Chr.I. Giannoutsos, E.V. Tsianos

SUMMARY

We report a 63 years old man with hand morhea who was admitted because of 6 weeks history of weight loss, weakness, low grade fever and jaundice. Physical examination revealed jaundice, hand morphea and a thin patient. Laboratory tests revealed aneamia, increased serum transaminase levels and an every day increasing of alkaline phosphatase, gamma-glutamyl transpeptidase and direct bilirubin, with a 3-fold increasing of Ca 19.9. The U/S, C.T and MRI of the abdomen were in favor of malignacy in the head of pancreas althought ERCP was within normal limits. Serologic tests for microbial infections were negative but immunoserologic tests, revealed ANA +1/160 (type fine speckled), AMA (-), SMA (-), centromere antibody (-), cryoglobulins (-), RF=1/320, C3=34 ui/ml, C4<6 ui/ml.

Liver biopsy revealed autoimmune cholangitis and the patient was started on 0,5 mg/kg methylprednisolone. He recovered totally within 2 months and he is still alive in exellent health with normal clinical and laboratory profile. It is known that scleroderma can co-exist with other autoimmune phenomena. We add to this that also a localized scleroderma (morphea) can co-exist with autoimmune cholangitis presenting as pangreatic malignancy.

Althought in this case the clinical, serological and radiological findings, exept ERCP, were in favor of neoplasia, immunoserologic tests and liver biopsy offered the true diagnosis before unnessescary laparotomy was performed.

Department of Internal Medicine, Medical School of Ioannina, Ioannina, Greece

Author for correspondence:

E.V. Tsianos, Professor of Medicine-Gastroenterology, University Hospital of Ioannina, 451 10 Greece **Key words:** autoimmune cholangitis, morphea, Ca19.9, ERCP, pancreatic malignancy, (autoimmune pancreatitis).

INTRODUCTION

Autoimmune cholangitis (AIC) has been described since 1987 and it represents an overlap syndrome between autoimmune hepatitis (AIH) and primary biliary cir-rhosis (PBC). Its major distinguishing feature from PBC is the absence of antimitochondrial antibodies (AMA) and the antibodies against the E2 subunits of the pyruvate deydrogenase complex. Patients with AIC have also been reported to have serum antibodies to carbonic anhydrase II (CA-II) and AIC is suggested to be induced by CA-II immunization in susceptible strains of mice. ²

It is therefore logically suggested that AIC is a subgroup of PBC, AMA-negative type³ with respect to the four possible combinations of AMA and antinuclear antibo-dies (ANA) in autoimmune liver diseases.⁴ It is also suggested that in both AIC and PBC there is an elevated activity of gamma delta T lymphocytes in blood and livers of patients as well as in other liver autoimmune diseases.⁵ They include generally the same messangers for inflammation such as cytokines IL-1, IL-6, IL-8, TNF. The expression takes place in HLA II and a receptor for IgA from blood to bile is detected.⁶ A case report also described a patient diagnosed initially with PBC and finally proved another case of AIH.⁷

The biochemical profile of AIC typically has a chole-static component with elevations of serum alkaline phosphatase (ALP) and gamma - glutamyltranspeptidase (g-GT). Hepatocellular inflamation, however, as reflected in serum aminotransferase elavations, can still predominate.

Seropositivity for ANA and SMA (smoth muscle an-

tibodies) is commonly present in AIC and clinical, biochemical and histologic abnormalities usually improve during corticosteroid therapy with a rapidity more suggestive of AIH and PBC. Also ursodeoxycholic acid (UDCA) and azathioprine are suggested therapeutically.

Histological findings in AIC are similar to those of PBC at an early stage.

We can distinguish AIC from PBC due to the significantly higher incidence of asthenia, higher and earlier incidence of liver failure and higher ANA titers and serum IgG of the first.⁸ Also a differential diagnosis of AIC from systemic mastocytosis is said to be included as rare cause of non cirrhotic portal hypertension.⁹

CASE REPORT

A 63 years old man diagnosed with hand morphea (localized scleroderma) for the last 10 years was admitted to our hospital because of 6 weeks history of weight loss (10 Kgr), weakness, low grade fever up to 38°C and jaundice.

Physical examination revealed hand morphea, jaundice and a thin person with neoplastic appereance.

Laboratory exams revealed: Ht:36.4%, WBC:6700, ESR:78 mm/h, INR:1.3, ALT:478, AST:385, g-GT:129, ALP:707, TBL:3,5, DBL:2,8, AMS:65 UI/ml, (urine amylase had a three fold increase above the normal value), LDH:225 UI/ml, CRP (-) and thyroid function within normal limits. Antibodies for CMV, EBV, toxoplasma, HSV1, HSV2, leptospira interr, HAV IgMAb, HBsAg, antiHBc IgM and IgG, anti HBS, anti HCV, HIV1 Ab, HIV2 Ab all proved negative. Tumor markers CEA, aFP, PSA were within normal limits but Ca 19.9 was 250 UI/ml (normal value up to 37 UI/ml).

Serum electrophoresis revealed hypergammaglobulinaemia with no special characteristics, serum IgG was 1360mg/dl (normal values: 700-1500), direct coombs was anti IgG+2, anti IgA-, anti IgM, anti C3C-, anti C3d- and indirect coombs (-). Immunoserologic tests revealed RF=1/320, C3=34UI/ml, C4<6UI/ml, cryoglobulins (-), ANA+1/160 (type fine speckled), AMA (-), SMA (-), centromere antibody (-).

In the 7th day of admission Ca 19.9, gamma - glutamyl transpeptidase, ALP and DBL had a 3-fold increase.

Abdominal ultrasound showed only eliminated echo in pancreas (Figure 1), C.T revealed small kidney kysts and anomogeneity in the head of pancreas (Figure 2) and MRI suggested enlargement of the head of pancre-

as and lymph nodes of 1,8 cm near kidneys. In contrast ERCP proved within normal limits. A liver biopsy was decided before performing laparotomy and the histologic findings were compatible with autoimmune cholangitis with no signs for cirrhosis (piecemeal and spotty necrosis). In fact, there was evidence of portal infiltration (more lymphocytic and less polymorphonuclear) but with no damage of the liver architecture and the pericholangial tissue.

The patient was started on 0,5 mg/Kg methylprednisolone and ursodeoxycholic acid (UDCA) and recovered totally within 2 months period. He is still living in excellent health status with normal clinical and laboratory profile, including Ca 19-9 which turned to normal values in the first month of treatment.

DISCUSSION

We reported a case of autoimmune cholangitis (AIC)

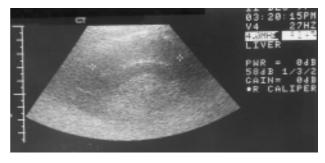

Figure 1. Ultrasonography showing hypo-echogeneity of the pancreas compatible with inflammation or oedema.

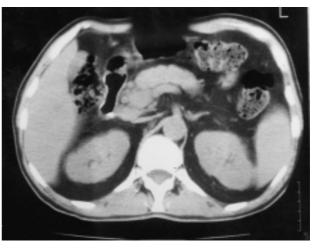

Figure 2. CT scan revealing enlargement and anomogeneity of the head of the pancreas.

52 K.H. KATSANOS et al

as another autoimmune manifestation following localized scleroderma (hand morphea or sclerodactyly) and presenting as pancreatic malignancy. It is well known that in PBC, minor forms of scleroderma are observed in about 10% of cases. However, anticentromere antibodies are found in 10-20% of cases. Liver damage in patients with scleroderma is rare as well as in Sjogren's Syndrome.¹¹

It is essential that liver biopsy must be performed in every patient with autoimmune phenomena involving liver disfunction or suspicion of pancreatic malignancy from the laboratory and the radiologic exams before deciding laparotomy. Moreover the differential diagnosis between AIC and PSC of the small bile ducts should always be in consideration and it is usually a very difficult clinical problem to solve. There is also under consideration the theory that AIC is a PBC subgroup or cases diagnosed as AIC are often hepatic types of PBC.

We must notice that Ca 19.9 can be elevated in AIC. It is well known that the elevation of Ca 19.9 over 200 ui/ml is 95% sensitive for pancreatic or bile duct malignancy. Also statistically significant positive correlations were observed between Ca 19.9 and AST, ALT, ALP, TBL, and negative correlations with albumin and g-GT. The increased production of Ca 19.9 from the biliary epithelial cells and the decreased clearance due to cholestasis may be contibuting to the elevation of Ca 19.9 in the bloodstream. 13

The proposed treatment of AIC is ursodeoxycholic acid (UCDA) and prednisolone even though is some cases beneficial results have not been impressive (inflammation reduced but γ -GT and bile duct lesions persist). ^{1,14-16} It is also referred that treatment with UDCA or orthotopic liver transplatation (OLT) resulted in similar outcomes in AMA negative and AMA positive patients (AIC and PBC). ¹⁷

Finally in this rare case of autoimmune cholongitis coexisting with hand morphea we are not permitted to exclude the diagnosis of co-existing autoimmune pancreatitis strongly supported by the radiologic and serologic exams although we never performed pancreatic biopsy for evident reasons. This diagnosis could possibly be an acceptable explanation for this 3-fold increase of urine amylase, the 8-fold increase of Ca 19-9 and of the radiologic imaging consisting in enlargement, anomogeneity and oedema of the pancreas. By radiologic methods, there were more implications for a neoplastic procedure of the head of the pancreas than for pancreatitis. It is difficult to locate this suggested autoimmune pancre-

atitis only in the head rather the whole pancreas. A possible explanation could be the anatomical relation of the biliary system with the head of the pancreas as well as the fact of sharing common routs in the heliac net of lymph nodes and the regional blood stream.

REFERENCES

- Zakim D, Boyer Th. Hepatology, volume II, 3d ed. Philadelphia: W.B Saunders company, 1997.
- Veno Y, IshiM, Takahashi S, Igarashi T, Toyota T, La Russo NF. Different susceptibility of mice to immune mediated cholangitis induced by immunization with carbonic anhydrase II. Lab. Invest 1998; 78 (5): 629-637.
- Kaserer K, Exner M, Mosberger I, Penner E, Wrba F. Characterization of the inflammatory infiltrate in autoimmune cholangitis. A morphological and immunohistochemical study. Wirchows Arch 1998; 432 (3): 217-222.
- Goodman ZD, McNally PR, Davis DR, Ishak KG. Autoimmune cholangitis: a variant of primary biliary cirrhosis. Clincopathologic and serologic correlations in 200 cases. Dig Dis Sci 1995; 40 (6): 1232-1242.
- Martins EB, Graham AK, Chapman RW, Fleming KA. Elevation of gamma delta T lymphocytes in peripherial blood and livers of patients with primary sclerosing cholangitis and other autoimmune liver diseases. Hepatology 1996; 23 (5): 988-993.
- Koskinas I. Autoimmune disorders in small bile ducts. In: 17th Panellenic Congress in Gastroenterology. Athens, 1997, pp. 390-395.
- 7. Colombato LA., Alvarez F, Cote J, Huet PM: Autoimmune cholangiopathy: the result of consecutive primary biliary cirrhosis and autoimmune hepatitis? Gastroenterology 1994; 107 (6): 1839-1843.
- 8. Sanchez Pobre P, Castellano G, Colina F, Dominguez P, Rodriguez C, Langaetal F. Antimitochondrial antibody negative chronic nonsuppurative destructive cholangitis. Atypical primary biliary cirrhosis or autoimmune cholangitis? J Clin Gastroenterol 1996; 23 (3): 191-198.
- Kyriakou D, Kouroumalis E, Konsolas J, Oekonomaki H, Tzardi M, Kanavaros P, et al. Systemic mastocytosis: a rare cause of noncirrhotic portal hypertension simulating autoimmune cholangitis - report of four cases. Am J Gastroenterol 1998; 93 (1): 106-108.
- Manns MP. Recent developments in autoimmune liver diseases. J Gastroenterol Hepatol 1997; 12 (9-10): S256-S271.
- 11. Archimandritis A, Tjivras M, Tsirantonaki M, Hatzis G, Delladetsima I. Sjogren's syndrome with antimitochondrial antibody negative primary biliary cirrhosis: a case of autoimmune cholangitis. J. Clin. Gastroenterol. 1995; 20 (3): 268-270.
- Pleskow DK. Evaluation of a serologic marker Ca 19.9 in the diagnosis of pancreatic canser. Ann. Int. Med. 1989; 110: 704.
- 13. Maestranzi S, Premioslo R, Mitchell H, Sherwood RA. The effect of benign and malignant liver disease on the

- tumor markers Ca 19-9 and CEA. Ann Clin Biochem 1998; 35 (Pt1): 99-103.
- 14. Heathcote J. Autoimmune cholangitis. Gut 1997; 40 (4): 440-442.
- 15. Czaja AJ. The variant forms of autoimmune hepatitis. Ann Intrern Med. 1996; 125 (7): 588 598.
- 16. Sherlock S.Ludwig Symposium on biliary disorders. Autoimmune cholangitis: a unique entity? Mayo Clin Proc
- 1998; 73 (2): 184-190.
- 17. Kim WR, Poterucha JJ, Jorgensen RA, Batts KP, Homburger HA, Dickson ER, et al. Does antimitochondrial antibody status affect response to treatment in patients with primary biliary cirrhosis? Outcomes of ursodeoxycholic accid theraphy and liver transplantation. Hepatology 1997; 26 (1): 22-26.