Narrow-band imaging for diagnosis of squamous cell carcinoma in the anal canal

Yoji Takeuchi^{a,b}, Artur Nemeth^b, Otto Ljungberg^c, Ervin Toth^b, Henrik Thorlacius^d

Osaka Medical Center for Cancer and Cardiovascular Diseases, Osaka, Japan; Malmö, Skåne University Hospital, Lund University, Malmö, Sweden

A 61-year-old man with a history of rectal bleeding and hemorrhoids underwent colonoscopy and a 15 mm large flat lesion with scattered reddish spots was detected in the anal canal at the dentate line (Fig. 1A). Narrow-band imaging showed dilated, tortuous, and irregular microvessels with intraepithelial papillary capillary loop patterns (Fig. 1B), similar to squamous cell carcinoma of the esophagus [1,2]. The lesion was treated by underwater endoscopic mucosal resection without submucosal injection. The polyp was completely immersed in water, the lumen was deflated (Fig. 1C), and a polypectomy snare (13 mm, Captivator[™], Boston Scientific) was used to resect it in two pieces with a piecemeal technique. The lesion was completely removed without any bleeding or signs of perforation (Fig. 1D). The patient went home the same day and experienced no complication. Pathology showed a poorly differentiated squamous cell carcinoma (Fig. 2) with positive staining for P16, a marker of human papilloma virus infection, and Ki-67, but the level of invasion was uncertain and the patient was referred for chemoradiotherapy.

Squamous cell carcinoma of the anal canal is a rare cancer in the gastrointestinal system [3] and can easily be overlooked during colonoscopy. This unusual case shows that digital chromoendoscopy using narrow-band imaging can be useful to help identify anal squamous cell carcinoma.

Departments of ^aGastrointestinal Oncology, Osaka Medical Center for Cancer and Cardiovascular Diseases, Osaka, Japan (Yoji Takeuch); ^bClinical Sciences, Section of Endoscopy (Yoji Takeuchi, Artur Nemeth, Ervin Toth); ^cClinical Sciences, Section of Pathology (Otto Ljungberg); ^dClinical Sciences, Section of Surgery (Henrik Thorlacius), Malmö, Skåne University Hospital, Lund University, Malmö, Sweden

Conflict of Interest: None

Correspondence to: Henrik Thorlacius, M.D, Ph.D., Department of Clinical Sciences, Malmö, Section of Surgery, Skåne University Hospital, Lund University, 205 02 Malmö, Sweden, Tel.: +46 40 331000, Fax: +46 40 336207, e-mail: henrik.thorlacius@med.lu.se

Received 27 November 2016; accepted 6 December 2016; published online 22 December 2016

DOI: https://doi.org/10.20524/aog.2016.0115

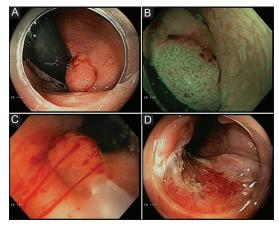

Figure 1 (A) Endoscopic view of a 15-mm large lesion in the anal canal at the dentate line. (B) Narrow-band imaging reveals a microvascular pattern of dilated, tortuous, and irregular capillaries with intraepithelial papillary vascular loops. (C) The lesion was treated by underwater endoscopic mucosal resection. (D) The polyp was completely removed by piecemeal resection

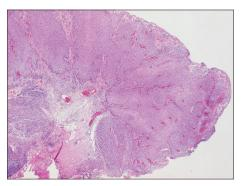

Figure 2 Microscopic image showing poorly differentiated squamous cell carcinoma

References

- Yoshida T, Inoue H, Usui S, Satodate H, Fukami N, Kudo SE. Narrow-band imaging system with magnifying endoscopy for superficial esophageal lesions. *Gastrointest Endosc* 2004;59:288-295.
- 2. Inoue H, Kaga M, Ikeda H, et al. Magnification endoscopy in esophageal squamous cell carcinoma: a review of the intrapapillary capillary loop classification. *Ann Gastroenterol* 2015;**28**:41-48.
- 3. Clark MA, Hartley A, Geh JI. Cancer of the anal canal. *Lancet Oncol* 2004;5:149-157.