

Oncologic outcomes of patients with resectable primary gastric squamous cell carcinoma: a systematic review

Dimitrios Schizas^a, Dimitrios Papaconstantinou^b, Athanasios Syllaos^a, Vasileia Ntomi^b, Stylianos Kykalos^c, Gerasimos Tsourouflis^a, Constantinos Nastos^b, Evangelos Misiakos^b, Emmanouil Pikoulis^b

National and Kapodistrian University of Athens, Laikon General Hospital; National and Kapodistrian University of Athens, Attikon University Hospital, Greece

Abstract

Background Primary gastric squamous cell carcinoma (PGSCC) is an uncommon type of gastric malignancy estimated to comprise around 0.04-0.5% of all gastric malignancies. PGSCC's long-term survival has been quoted to range from 17-50% depending on stage, with surgery arguably representing the most useful modality for prolonging oncologic survival. Nevertheless, reliable data on its effectiveness are still lacking in the literature.

Method A systematic literature search of the Medline, Cochrane library and Scopus databases was undertaken, to identify cases of surgically managed PGSCC reporting patient-related outcomes.

Results In total, 23 case reports and 1 case series incorporating 38 patients were identified. Mean patient age was 61.2 years and the male/female ratio was 18:1. Most tumors were high-stage at the time of diagnosis, with the T4 stage predominating in the patient pool (n=15, 50%) along with a high percentage of lymphatic spread (N positive tumors, n=15, 47%). All patients underwent curative-intent surgical resection and were subsequently followed for an average of 30.7±14 months. Extrapolated survival data revealed a projected 3- and 5-year overall survival of 62.2% and 51.9%, respectively, while the 3-year probability for being disease-free was calculated to be 30.8%. T4 stage and lymphatic spread were found to be predictors of poor survival in univariate but not in multivariate analysis.

Conclusion Notwithstanding the methodological limitations inherent to the present review, the obtained results, when superimposed on existing cross-sectional survival data, suggest significantly enhanced patient survival following surgery, solidifying its role in the management of patients with PGSCC.

Keywords Primary gastric squamous cell carcinoma, gastric cancer, systematic review

Ann Gastroenterol 2022; 35 (XX): 1-9

^aFirst Department of Surgery, National and Kapodistrian University of Athens, Laikon General Hospital, Athens, Greece (Dimitrios Schizas, Athanasios Syllaos, Gerasimos Tsourouflis); ^bThird Department of Surgery, National and Kapodistrian University of Athens, Attikon University Hospital, Athens, Greece (Dimitrios Papaconstantinou, Vasileia Ntomi, Constantinos Nastos, Evangelos Misiakos, Emmanouil Pikoulis); ^cSecond Propedeutic Department of Surgery, National and Kapodistrian University of Athens, Laikon General Hospital, Athens, Greece (Stylianos Kykalos)

Conflict of Interest: None.

Correspondence to: Dimitrios Papaconstantinou, MD, Third Department of Surgery, Attikon University Hospital, 1 Rimini Str., 12462 Athens, Greece, e-mail: dimpapa7@hotmail.com

Received 30 December 2021; accepted 24 February 2022; published online 12 May 2022

DOI: <https://doi.org/10.20524/aog.2022.0715>

This is an open access journal, and articles are distributed under the terms of the Creative Commons Attribution-NonCommercial-ShareAlike 4.0 License, which allows others to remix, tweak, and build upon the work non-commercially, as long as appropriate credit is given and the new creations are licensed under the identical terms

Introduction

Primary gastric squamous cell carcinoma (PGSCC) is an uncommon type of gastric malignancy. Although the true prevalence of this disease cannot be accurately measured because of its rarity, it is roughly estimated to be around 0.04-0.5% of all gastric neoplasms [1-3]. Pure PGSCC closely resembles squamous cell carcinomas (SCCs) encountered in other organs and can be distinctively identified by the criteria established by Boswell and Helwig [4], i.e., the formation of keratinizing cell masses with pearl formation, the mosaic pattern of cell arrangement, the presence of intercellular bridges and the identification of keratin within neoplastic cells. In 2011, the Japanese Gastric Cancer Association published their updated diagnostic criteria, which postulate that: (i) PGSCC should originate entirely from the gastric mucosa; and (ii) all tumor cells must be squamous neoplastic cells, without a glandular component.

The exact pathogenetic mechanism leading to the development of SCC in the stomach is yet to be determined.

Boswell and Helwig [4] hypothesized that gastric SCC arises from metaplastic foci thought to exist as a response to injurious insults, such as corrosive agent ingestion or peptic ulcer disease, or conceivably from chronic exposure to tobacco and alcohol [5,6]. Although this explanation is the most plausible one, it has also been suggested that ectopic squamous cell nests encountered in the stomach may also arise *de novo* from gastric pluripotent stem cells, which undergo malignant transformation and thus give rise to PGSCCs [7]. Attempts at identifying a causal link between human papilloma virus infection and squamous cell gastric cancer have been unsuccessful to this date [8,9].

Taking into account the histologic resemblance of PGSCC to other types of SCC, a similarly aggressive tumor behavior is to be expected. Reports suggest that the prognosis of this particular subtype of gastric cancer is poor [10,11], with expected survival rates of 17-50%, depending on stage and surgical resectability [3,11]. Although surgery combined with chemotherapy and/or radiation therapy is pursued in the treatment of patients with PGSCC, it should be emphasized that reliable long-term data on its effectiveness are still lacking. The aim of the present systematic review was to identify potential prognostic factors related to the oncologic survival of patients with resectable PGSCC and to gauge their long-term survival rates.

Materials and methods

Search strategy

A systematic literature search for articles published until December 2021 was performed using Medline, Cochrane library and Scopus databases. The MESH terms, used in combination with the Boolean operators AND/OR, were: “gastric malignancies”, “primary”, “gastric squamous cell carcinoma”, “gastrectomy”. Two authors (AS, DP) independently screened the obtained abstract list for potentially eligible articles and after full-text evaluation they were evaluated for inclusion in the systematic review. The reference lists of all potentially eligible studies were manually reviewed for any further publications of relevance. Any discrepancies were resolved by a third author (DS). The present systematic review was conducted according to PRISMA guidelines [12].

Inclusion and exclusion criteria

Studies were considered eligible if the following criteria were met: 1) studies reporting cases of PGSCC; and 2) involved neoplasms were surgically excised with curative intent. Exclusion criteria were: 1) SCCs not originating from the stomach; 2) metastatic SCCs; 3) primary gastric SCCs not surgically excised or excised with palliative intent; 4) not curative-intent surgery; 5) studies not in the English language;

6) non-human studies; and 7) letters/reviews/editorials without explicit data on patient therapy and survival.

Data extraction and data of interest

Data extracted from eligible studies were entered into standardized Excel spreadsheets (Microsoft, Redmond, Washington, USA) independently by 2 authors (AS, DP) and were subsequently crosschecked for accuracy and completeness by a third author (DS). All ensuing disagreements were resolved by consensus. Data of interest were the name of the first author, the year of publication, the type of study, the number and demographics of patients involved, the characteristics of the tumor involved (location, size, Borrmann classification), as well as oncologic (TNM classification, type of adjuvant therapy employed) and survival outcomes.

Statistical analysis

Survival time was measured as the period from the date of surgery until death or recurrence or until the most recent follow up. Overall and disease-free survivals were extrapolated using the Kaplan-Meier method. Prognostic factors associated with survival evaluated in this study included age, sex, Borrmann classification, T-stage, N-stage, and use of adjuvant therapy. Univariate and multivariate analyses were performed using the Cox proportional hazards method and all computations were performed using the SPSS statistical package version 26 (SPSS Inc, Chicago, IL, USA). All P-values equal to or less than 0.05 were considered statistically significant.

Results

The initial database search yielded 991 results in total, of which 24 met the inclusion/exclusion criteria described above. The PRISMA flowchart of study selection is depicted in Fig. 1. The entire study pool was comprised of 23 case reports and 1 retrospective cohort study, totaling 38 patients with PGSCC [1,2,19-28,9,29-32,11,13-18] (the details of the included studies are available as Supplementary Table 1). Included studies were published between 2004 and 2019.

Overall, 38 patients (36 male, 2 female), with mean age 61.2 years, were identified. The majority of evaluated tumors were located in the gastric body (n=13, 34.3%), followed by the cardia (n=10, 26.3%), the antrum (n=8, 21%), and the fundus (7, 18.4%). With regard to the endoscopic appearance of the PGSCC, most lesions were either polypoid (Borrmann type I, n=14, 40%) or fungating (Borrmann type II, n=13, 37.3%), with a minority being ulcerated (Borrmann type III, n=7, 20%) or diffuse (Borrmann type IV, n=1 (2.7%). Preoperative staging data were available for a total of 22 patients, all of whom underwent preoperative endoscopy and computed tomography imaging. Additional imaging with positron emission tomography (PET)

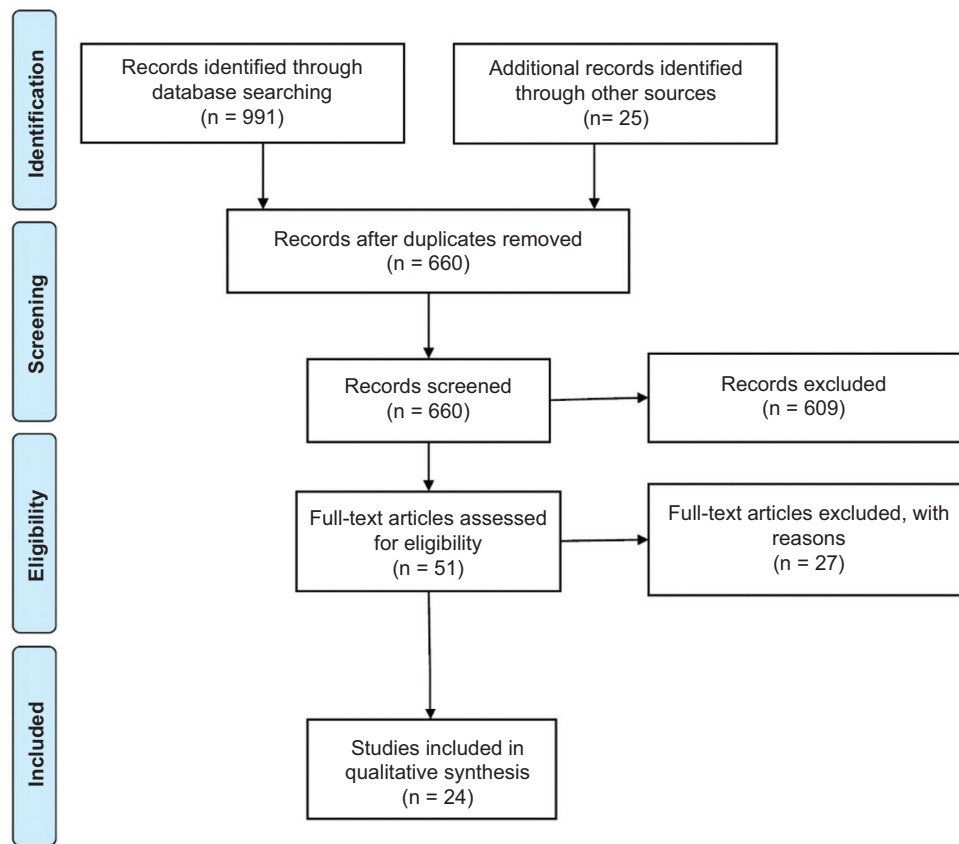

Figure 1 PRISMA flowchart of study selection

was performed in 4 (19.3%) patients and endoscopic ultrasound (EUS) in a single patient (4.5% of the entire patient pool). Most tumors were high stage at the time of diagnosis, with the T4 stage predominating in the patient pool ($n=15$, 50%), along with a high percentage of lymphatic spread (N positive tumors, $n=15$, 47%). Only one patient received neoadjuvant chemotherapy, while 20 patients (60%) received postoperative adjuvant chemotherapy, 3 underwent radiation therapy (10%) and 12 patients (40%) did not receive any adjuvant treatment. Patients were followed-up for an average of 30.7 ± 14 months. During the follow up, 11 cases of death and 9 cases of disease recurrence occurred. Table 1 summarizes the above findings. The adjuvant and neoadjuvant regimens utilized are detailed in Supplementary Table 2.

Survival analysis

The cumulative 3- and 5-year survival probabilities were estimated to be 62.2% and 51.9%, respectively. Regarding disease-free survival, the 3-year probability for being disease free was calculated to be 30.8%. The Kaplan-Meier survival curves for overall and disease-free survivals are depicted in Fig. 2 and 3. In total, 21 patients remained alive at the end of their follow up, with 8 of them (38%) being disease-free.

During univariate analysis of factors prognostic for overall survival, only the T4-stage and lymphatic spread were

statistically significant predictors of the risk of death from PGSCC ($P=0.019$ and 0.05 , respectively). When introduced into a multivariate model, however, neither of these variables exhibited statistical significance (Table 2).

Discussion

The paucity of existing literature on PGSCC is a major impediment in the process of understanding this disease and hinders our ability to formulate effective evidence-guided treatment plans. To overcome this obstacle, the present review is the first attempt to summarize all existing literature regarding the outcomes following surgery for PGSCC.

According to our results, PGSCC shows a greater preponderance for male patients, with an estimated 18:1 male: female ratio, and a mean patient age of 61.2 years. These findings suggest that PGSCC is a disease of the 7th decade of life that exhibits an incidence pattern resembling that of other squamous neoplasms of the aerodigestive tract. Although the present patient sample is small, it does suggest that PGSCC shares, at least partly, the same risk factors as esophageal SCC.

The study by Akce *et al* [3] is, to this date, the largest report on patients with PGSCC, having accumulated 836 patients through national database searching. Their findings with regard to PGSCC demographics are in line with those obtained

Table 1 Characteristics of the pooled patient cohort

Characteristics	PGSCC (n=38)
Age (mean±SD)	61.2±15.5
Male/Female n, (%)	36 (94.7)/2 (5.3)
Location n, (%)	
Body	13 (34.3%)
Fundus	7 (18.4%)
Antrum	8 (21%)
Cardia	10 (26.3%)
Borrmann classification n, (%)	
I	14 (40%)
II	13 (37.3%)
III	7 (20%)
IV	1 (2.7%)
Preoperative staging	
Computed tomography	22 (100%)
PET scan	4 (18.3%)
Endoscopic ultrasound	1 (4.5%)
T stage n, (%)	
T2	2 (6.7%)
T3	13 (43.3%)
T4	15 (50%)
N stage n, (%)	
N0	17 (53%)
N1	7 (21.9%)
N2	2 (6.3%)
N3	6 (18.8%)
Type of surgery n, (%)	
Total gastrectomy	9 (41%)
Subtotal gastrectomy	3 (13.6%)
Proximal gastrectomy	5 (22.7%)
Distal gastrectomy	5 (22.7%)
D2 lymphadenectomy	8 (36.4%)
<i>En bloc</i> resection of other organs	5 (22.7%)
Neoadjuvant therapy n, (%)	1 (2.6%)
Adjuvant therapy n, (%)	20 (60%)
Chemotherapy	20 (60%)
Radiation therapy	3 (10%)
None	13 (40%)
Length of follow up (mean±SD)	30.7±14

PET, positron emission tomography; PGSCC, primary gastric squamous cell carcinoma; SD, standard deviation

by the present systematic review, further revealing that the vast majority of gastric SCC cases (73.4%) are not amenable to surgery, and in fact the investigators observed that squamous histology is independently associated with poor patient survival.

Whatever the case may be, it must be acknowledged that PGSCC grows indolently and presents with nonspecific clinical symptoms, not unlike those associated with other gastric malignancies. This is in fact supported by the results of the systematic review, which demonstrated that most PGSCCs are large, averaging 7.1 cm in size, and present at a locally advanced stage (T3-T4, node positive) in their vast majority. Endoscopy is unable to distinguish between PGSCC and gastric adenocarcinoma, because of the macroscopic resemblance between the 2 types of lesion (Borrmann type I

being the most common presentation for PGSCC); however, the histopathologic positive staining for p63 and cytokeratins 5, 6, 7 and 20 is unequivocally associated with PGSCC [1].

The treatment paradigm for this rare disease is the same as for other gastric malignancies. Nonetheless, it is uncertain whether oncologic outcomes in cases of localized disease are the same as in localized, resectable adenocarcinomas. Given the paucity of relevant literature on PGSCCs, we constructed a patient cohort from isolated cases to extrapolate survival data following surgical resection of these lesions. Kaplan-Meier curve analysis demonstrated 3- and 5-year overall survival to be approximately 62.2% and 51.9%, respectively, with even lower 3-year disease-free survival at 38% following curative intent surgery with or without adjuvant therapy. Akce *et al* [3], in their study, quote inferior 5-year overall survival rates of 14.7%, in a patient population that was largely managed non-operatively, mainly because of the presence of metastatic disease at presentation. These observations suggest that PGSCC amenable to surgical resection is likely to be associated with enhanced survival and metastatic disease is possibly an important factor influencing long-term oncologic outcomes.

Furthermore, T4 and node-positive stages were found to be significant negative predictors of survival in univariate but not in multivariate analysis. It is possible that this may be due to a type II statistical error related to the small accrued patient sample, although it is also possible that advanced T-stage correlates strongly with lymphatic spread and therefore cannot be assessed independently. Notwithstanding this limitation, survival following resection of non-metastatic PGSCC appears to be roughly equal to that following resection of gastric adenocarcinoma [33], and therefore surgery should be aggressively pursued whenever disease clearance is technically feasible, irrespective of T and N stage, in the effort to optimize oncologic outcomes.

As far as adjuvant therapy is concerned, no standardized treatment regimens have been established as yet, with most authors reporting the use of 5-FU or cisplatin-based drug combinations [14,16,27]. In our analysis, the use of adjuvant therapy was not associated with prolonged survival, nevertheless, given the lack of data, many factors were left unaccounted for, most importantly the performance status and comorbidities of included patients. In addition, radiotherapy was scarcely used: only in 2 patients of the entire cohort [20,23], for whom no follow-up data are available, and therefore no assumptions on its usefulness in the setting of PGSCC can be made. Taking into consideration the radiosensitivity of other squamous neoplasms of the digestive tract, we speculate that radiation therapy, in addition to chemotherapy, may be more effective in improving disease-free and overall survivals.

It must be emphasized that the present review inherently bears significant limitations that preclude the generalizability of the obtained results. More significantly, the small patient sample drawn from isolated case reports or small case series is thus highly subject to publication and indication biases. Moreover, a large number of patient and disease-related confounding factors were missing from the extracted reports

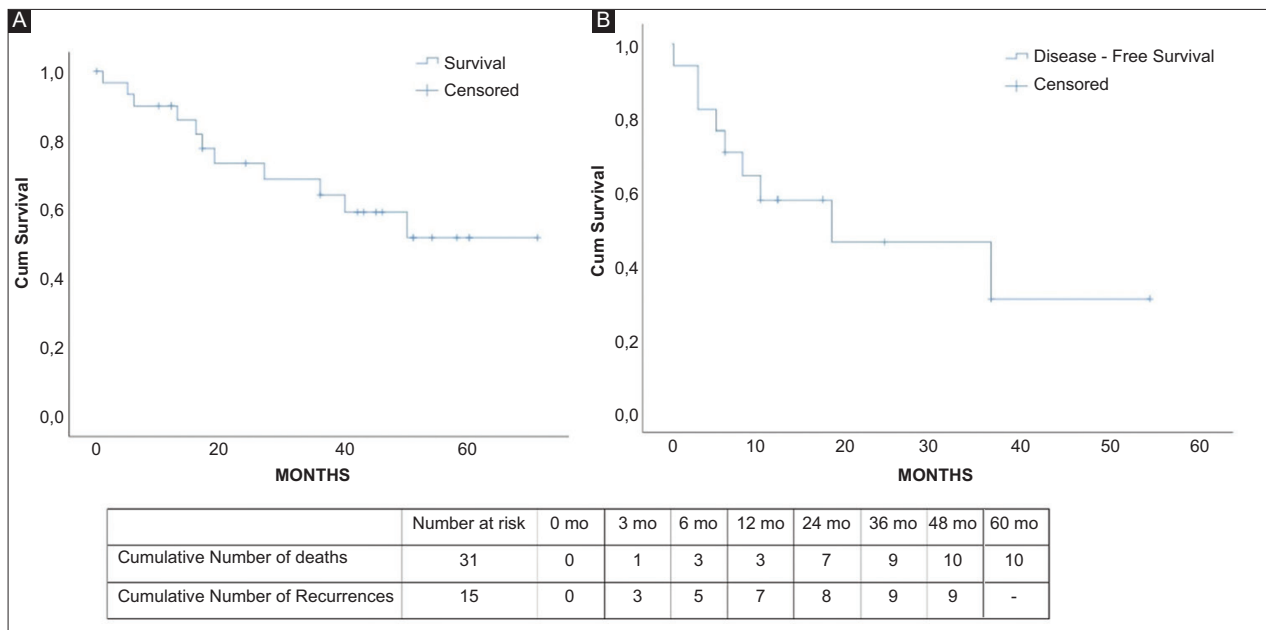

Figure 2 Kaplan-Meier curves of (A) overall survival and (B) disease-free survival

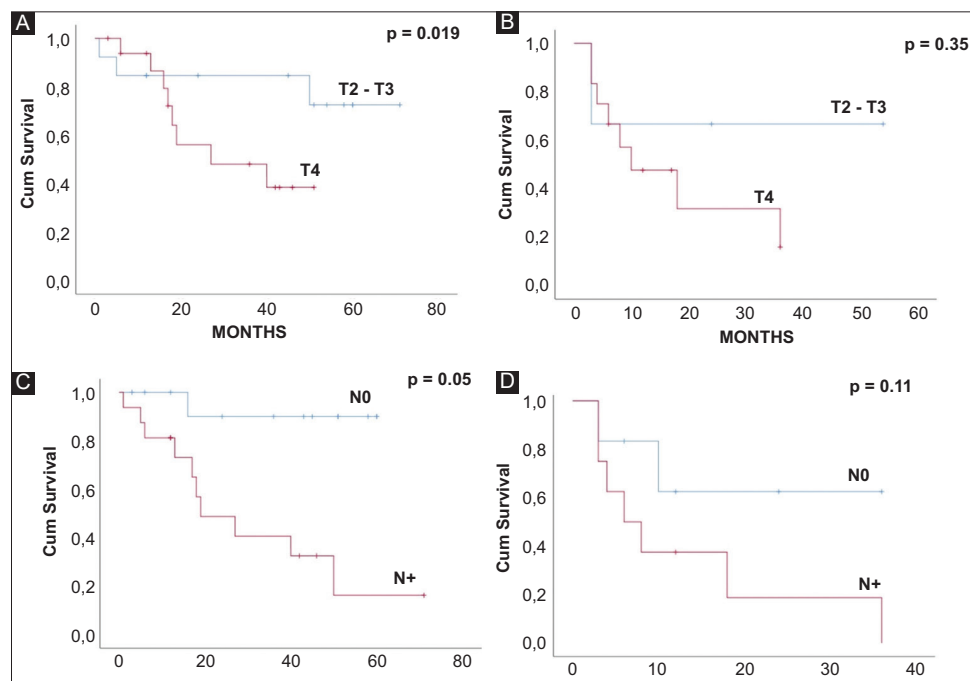

Figure 3 Kaplan-Meier curves of overall survival and disease-free survival stratified by tumor stage (panels A and B) and by lymph node status (panels C and D)

(most importantly, patient comorbidities and overall status, lack of standardized adjuvant treatment protocols and limited follow-up length), and this, when taken together with the possibility of selection bias, reduces the likelihood that the presented outcomes are an accurate cross-sectional portrayal of PGSCC. Instead, they are a reflection of all existing literature, aiming to provide a rough assessment of survival following curative-intent surgical management of PGSCC.

In conclusion, PGSCC is commonly diagnosed in advanced stages, yet survival appears to be on a par with that observed for the most commonly encountered gastric adenocarcinomas. Surgery, when applicable, is the mainstay of treatment and, when coupled with adjuvant therapy, may lead to survival rates of up to 50%. More frequent and thorough reporting of the outcomes of PGSCC patients is still required to elucidate the role of chemoradiotherapy in these particular neoplasms.

Table 2 Univariate and multivariate analyses of prognostic factors for overall survival

Factors	No. of patients	Univariate analysis		Multivariate analysis	
		Hazard ratio (95%CI)	P-value	Hazard ratio (95%CI)	P-value
Age			0.31		
≤65 years	18	Ref			
>65 years	14	1.8 (0.6-3.9)			
Sex			0.11		
Male	29	Ref			
Female	3	0.29 (0.08-9.37)			
Borrmann type			0.36		
I	13	Ref			
II, III, IV	19	0.54 (0.19-4.3)			
Size			0.99		
≤5 cm	10	Ref			
>5 cm	22	1 (0.1-2.5)			
T-stage			0.019		0.07
T2, T3	12	Ref		Ref	
T4	14	6.6 (1.4-10.2)		7.4 (2.1-8.7)	
N-stage			0.05		0.65
N0	15	Ref		Ref	
N1, N2, N3	14	3.94 (2.4-6.6)		1.5 (0.6-2.3)	
Adjuvant therapy			0.9		
Yes	23	Ref			
No	8	1.08 (0.1-4.9)			

CI, confidence interval

Summary Box

What is already known:

- Primary gastric squamous cell carcinoma (PGSCC) is a rare subtype of gastric cancer estimated to comprise around 0.04-0.5% of all gastric malignancies
- PGSCC is hypothesized to arise either from metaplastic foci surfacing as a response to injurious insults, or from gastric pluripotent stem cells undergoing malignant transformation
- The prognosis of this gastric cancer subtype is poor, with expected survival rates of 17-50%, depending on stage and surgical respectability

What the new findings are:

- Through systematic literature searching we identified 23 unique case reports and 1 case series of patients with PGSCC undergoing curative intent surgery
- Evaluated patients had predominantly T4 tumors, with a high likelihood of lymphatic spread
- Extrapolated survival data after curative-intent surgery indicated projected 3- and 5-year overall survival rates of 62.2% and 51.9%, respectively
- The estimated 3-year probability for being disease-free after curative-intent surgery was 30.8%

References

1. Guzman Rojas P, Parikh J, Vishnubhotla P, Oharriz JJ. Primary gastric squamous cell carcinoma. *Cureus* 2018;**10**:e2389-e2389.
2. González-Sánchez JA, Vitón R, Collantes E, Rodríguez-Montes JA. Primary squamous cell carcinoma of the stomach. *Clin Med Insights Oncol* 2017;**11**:1179554916686076.
3. Akce M, Jiang R, Alese OB, et al. Gastric squamous cell carcinoma and gastric adenosquamous carcinoma, clinical features and outcomes of rare clinical entities: a National Cancer Database (NCDB) analysis. *J Gastrointest Oncol* 2019;**10**:85-94.
4. Boswell JT, Helwig EB. Squamous cell carcinoma and adenoacanthoma of the stomach. A clinicopathologic study. *Cancer* 1965;**18**:181-192.
5. Eaton H, Tennekoon GE. Squamous carcinoma of the stomach following corrosive acid burns. *Br J Surg* 1972;**59**:382-387.
6. Vaughan WP, Straus FH 2nd, Paloyan D. Squamous carcinoma of the stomach after luetic linitis plastica. *Gastroenterology* 1977;**72**:945-948.
7. Straus R, Heschel S, Fortmann DJ. Primary adenosquamous carcinoma of the stomach. A case report and review. *Cancer* 1969;**24**:985-995.
8. Snietura M, Waniczek D, Piglowski W, et al. Potential role of human papilloma virus in the pathogenesis of gastric cancer. *World J Gastroenterol* 2014;**20**:6632-6637.
9. Hwang SH, Lee JH, Kim K, et al. Primary squamous cell carcinoma of the stomach: A case report. *Oncol Lett* 2014;**8**:2122-2124.
10. Meng Y, Zhang J, Wang H, et al. Poorer prognosis in patients with advanced gastric squamous cell carcinoma compared with adenocarcinoma of the stomach: Case report. *Medicine (Baltimore)* 2017;**96**:e9224.

11. Chen Y, Zhu H, Xu F, et al. Clinicopathological characteristics, treatment, and prognosis of 21 patients with primary gastric squamous cell carcinoma. *Gastroenterol Res Pract* 2016;**2016**:3062547.
12. Page MJ, McKenzie JE, Bossuyt PM, et al. The PRISMA 2020 statement: an updated guideline for reporting systematic reviews. *PLOS Med* 2021;**18**:e1003583.
13. Gao L, Tang X, Qu H, et al. Primary gastric squamous cell carcinoma presenting as a large submucosal mass: A case report and literature review. *Medicine (Baltimore)* 2020;**99**:e22125-e22125.
14. Yamagata Y, Saito K, Ban S, Fujii A, Oya M. The origin of p40-negative and CDX2-positive primary squamous cell carcinoma of the stomach: case report. *World J Surg Oncol* 2019;**17**:53.
15. Vailas MG, Syllaos A, Hasemaki N, et al. A type of neoplasia deadlier than gastric adenocarcinoma? Report of a case of primary gastric squamous cell carcinoma. *World J Surg Oncol* 2019;**17**:113.
16. Chang YS, Kim MS, Kim DH, et al. Primary squamous cell carcinoma of the remnant stomach after subtotal gastrectomy. *J Gastric Cancer* 2016;**16**:120-124.
17. Gao S, Chen D, Huang L, Dai R, Shan Y. Primary squamous cell carcinoma of the stomach: a case report and literature review. *Int J Clin Exp Pathol* 2015;**8**:9667-9671.
18. Wang G, Chen P, Shi L, Zhao W. Squamous cell carcinoma arising from an unknown primary site metastasizing to the stomach: a case report. *Oncol Lett* 2014;**7**:1063-1066.
19. Wakabayashi H, Matsutani T, Fujita I, et al. A rare case of primary squamous cell carcinoma of the stomach and a review of the 56 cases reported in Japan. *J Gastric Cancer* 2014;**14**:58-62.
20. Gülçiçek OB, Solmaz A, Özdoğan K, et al. Primary squamous cell carcinoma of the stomach. *Ulus cerrahi Derg* 2015;**32**:221-223.
21. Patnayak R, Reddy V, Radhakrishnan, Jena A. Primary squamous cell carcinoma of stomach: a rare entity - case report and brief review of literature. *J Surg Tech Case Rep* 2015;**7**:45-47.
22. Modi Y, Shaaban H, Parikh N, Guron G, Maroules M. Primary pure squamous cell carcinoma of the stomach treated with neoadjuvant chemotherapy and surgical resection. *Indian J Cancer* 2015;**52**:145.
23. von Waagner W, Wang Z, Picon AI. A rare case of a primary squamous cell carcinoma of the stomach presenting as a submucosal mass. *Case Rep Surg* 2015;**2015**:482342.
24. Wu X-D, Zhou Y, Fan R-G, Zhou B, Shi Q, Jia J. Primary squamous cell carcinoma of the stomach presenting as a huge retroperitoneal tumor: a case report. *Rev Esp enfermedades Dig organo Of la Soc Esp Patol Dig* 2016;**108**:283-284.
25. Mardi K, Mahajan V, Sharma S, Singh S. Primary squamous cell carcinoma of stomach: A rare case report. *South Asian J cancer* 2013;**2**:199.
26. Little M, Munipalle PC, Viswanath YKS. Primary squamous cell carcinoma of the stomach: a rare entity. *BMJ Case Rep* 2013;**2013**. DOI:10.1136/bcr-2013-009706.
27. Tokuhara K, Nakano T, Inoue K, Nakane Y, Kwon A-H. Primary squamous cell carcinoma in the gastric remnant. *Surg Today* 2012;**42**:666-669.
28. Callacondo D, Ganoza-Salas A, Anicama-Lima W, Quispe-Mauricio A, Longacre TA. Primary squamous cell carcinoma of the stomach with paraneoplastic leukocytosis: a case report and review of literature. *Hum Pathol* 2009;**40**:1494-1498.
29. Choi S-B, Park S-S, Oh S-Y, et al. Primary squamous cell carcinoma of the stomach that developed with Menetrier's disease. *Dig Dis Sci* 2007;**52**:1722-1724.
30. Yildirim Y, Akcali Z, Bilezikci B, Ozyilkan O. Primary squamous cell carcinoma of the stomach: a case report. *Tumori* 2005;**91**:440-442.
31. Hara J, Masuda H, Ishii Y, et al. Exophytic primary squamous cell carcinoma of the stomach. *J Gastroenterol* 2004;**39**:299-300.
32. Karaca G, Pekcici MR, Özer H, et al. Primary squamous cell carcinoma of the stomach in a 68-years-old man. *Geriatr Gerontol Int* 2011;**11**:119-120.
33. Asplund J, Kauppila JH, Mattsson F, Lagergren J. Survival trends in gastric adenocarcinoma: a population-based study in Sweden. *Ann Surg Oncol* 2018;**25**:2693-2702.

Supplementary material

Supplementary Table 1 Included studies and relevant information

First author [ref.]	PMID	Publication date	Type of study
Gao <i>et al</i> [13]	32899097	2020	Case Report
Yamagata <i>et al</i> [14]	30890174	2019	Case Report
Rojas <i>et al</i> [1]	29850384	2019	Case Report
Vailas <i>et al</i> [15]	31255175	2019	Case Report
Gonzalez-Sanchez <i>et al</i> [2]	28469507	2017	Case Report
Chang <i>et al</i> [16]	27433399	2016	Case Report
Gao <i>et al</i> [17]	26464735	2015	Case Report
Hwang <i>et al</i> [9]	25289093	2014	Case Report
Wang <i>et al</i> [18]	24944669	2014	Case Report
Chen <i>et al</i> [11]	27478431	2016	Case Series
Wakabayashi <i>et al</i> [19]	24765539	2014	Case Report
Gulcicek <i>et al</i> [20]	27528817	2016	Case Report
Patnayak <i>et al</i> [21]	27512553	2016	Case Report
Modi <i>et al</i> [22]	26838004	2015	Case Report
Waagner <i>et al</i> [23]	26185704	2015	Case Report
Wu <i>et al</i> [24]	26181433	2015	Case Report
Mardi <i>et al</i> [25]	24455626	2013	Case Report
Little <i>et al</i> [26]	23709554	2013	Case Report
Tokuhara <i>et al</i> [27]	22350299	2012	Case Report
Karaca <i>et al</i> [32]	21166967	2010	Case Report
Callacondo <i>et al</i> [28]	19467693	2009	Case Report
Choi <i>et al</i> [29]	17443414	2007	Case Report
Yildirim <i>et al</i> [30]	16459645	2005	Case Report
Hara <i>et al</i> [31]	15065010	2004	Case Report

Supplementary Table 2 Data on the utilized chemotherapy and radiotherapy regimens

First author [ref.]	Neoadjuvant chemotherapy	Adjuvant chemotherapy	Adjuvant radiation therapy dosing
Gao <i>et al</i> [13]	None	None	None
Yamagata <i>et al</i> [14]	None	S-1	None
Rojas <i>et al</i> [1]	None	5-fluorouracil	None
Vailas <i>et al</i> [15]	None	paclitaxel/carboplatin	None
Gonzalez-Sanchez <i>et al</i> [2]	None	n/a	None
Chang <i>et al</i> [16]	None	5-fluorouracil/cisplatin	None
Gao <i>et al</i> [17]	None	cisplatin/docetaxel	None
Hwang <i>et al</i> [9]	None	5-fluorouracil/cisplatin	None
Wang <i>et al</i> [18]	None	cisplatin/docetaxel	None
Chen <i>et al</i> [11]	None	None (n=8) Cisplatin-based or 5-fluorouracil-based (n=7)	50.4 Gy in 28 fractions (n=1)
Wakabayashi <i>et al</i> [19]	None	None	None
Gulcicek <i>et al</i> [20]	None	cisplatin/capecitabine	45 Gy in 25 fractions
Patnayak <i>et al</i> [21]	None	None	None
Modi <i>et al</i> [22]	carboplatin/paclitaxel	n/a	None
Waagner <i>et al</i> [23]	None	capecitabine/oxaliplatin	n/a
Wu <i>et al</i> [24]	None	5-fluorouracil/oxaliplatin	None
Mardi <i>et al</i> [25]	None	n/a	None
Little <i>et al</i> [26]	None	n/a	None
Tokuhara <i>et al</i> [27]	None	5-fluorouracil/cisplatin	None
Karaca <i>et al</i> [32]	None	None	None
Callacondo <i>et al</i> [28]	None	None	None
Choi <i>et al</i> [29]	None	5-fluorouracil/etoposide/cisplatin	None
Yildirim <i>et al</i> [30]	None	5-fluorouracil/cisplatin	None
Hara <i>et al</i> [31]	None	n/a	None